

Zappie, Adam
ID: Demel1101
74yr 72in 157lb
Male Caucasian
Medic:
Location: Room:
Comment:

09/18/01 17:21

Heart rate: 40 BPM
PR Int: 178 ms
QRS dur: 78 ms
QT/QTc: 394/323 ms
P-QRS-T axes: 49 50 49
Reviewed by:

CARDIOVISE DEC REPORT

ABNORMAL ECG:
NORMAL SINUS RHYTHM
MEDIUM ANTERIOR NON-ACUTE INFARCT
STRONG EVIDENCE OF LEFT VENTRICULAR HYPERTROPHY
S3, S4 DETECTED

UNCONFIRMED REPORT

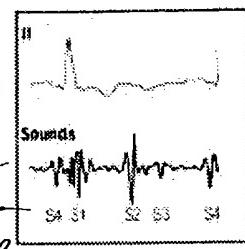

Illustration of estimated size and location of infarct

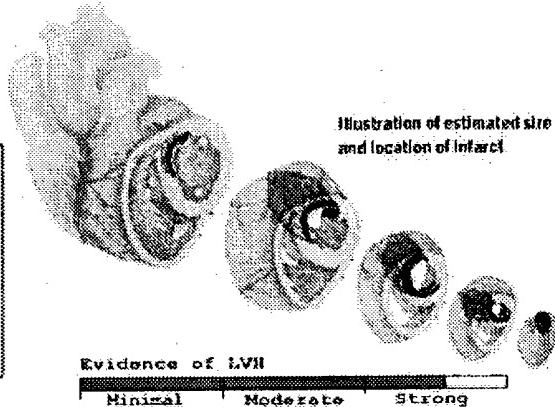

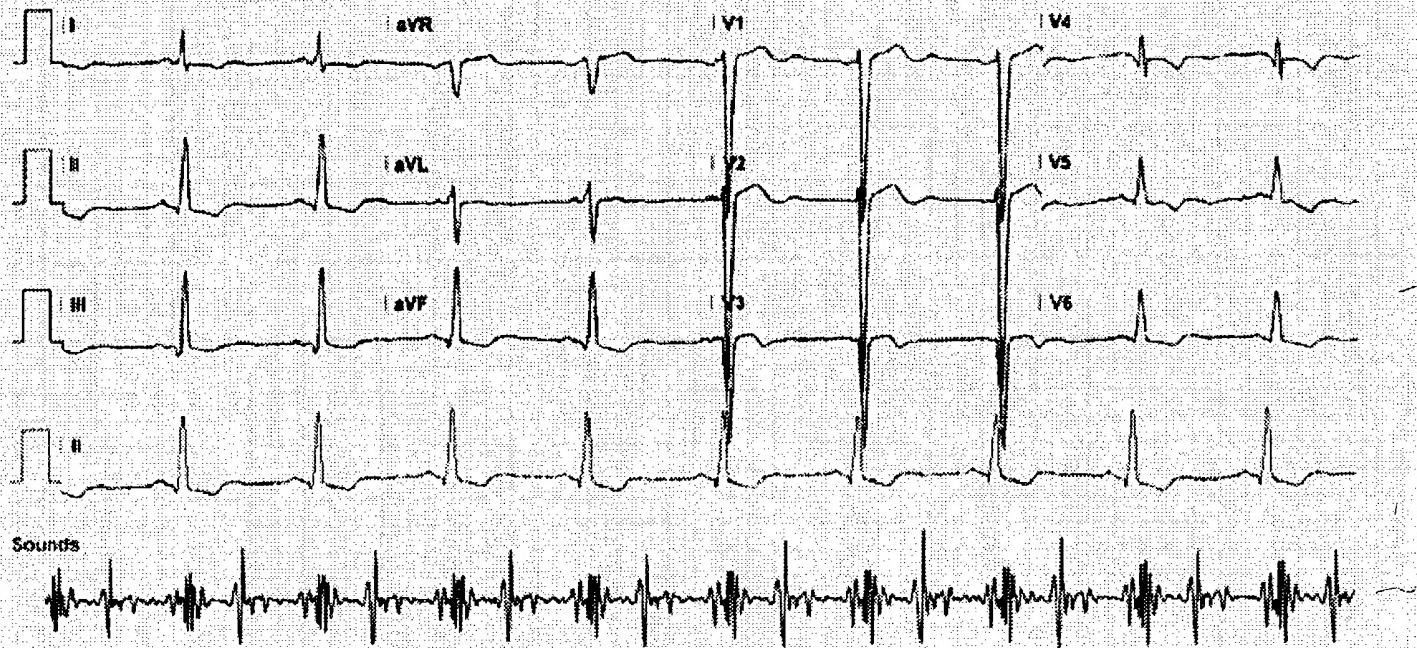

Fig 1

Sound System

202

203

Excluder

Table

204

Filter

Data

205

calc Sound Amplitude

206

Determine ECG Timing

207

Assess Sound Quality

208

Calculate Sound

209

Calculate S₂

210

Calculate S₃

211

Calculate S₄

212

Identify Sound

rhythm
interpretation
sound
ECG

Fig 2

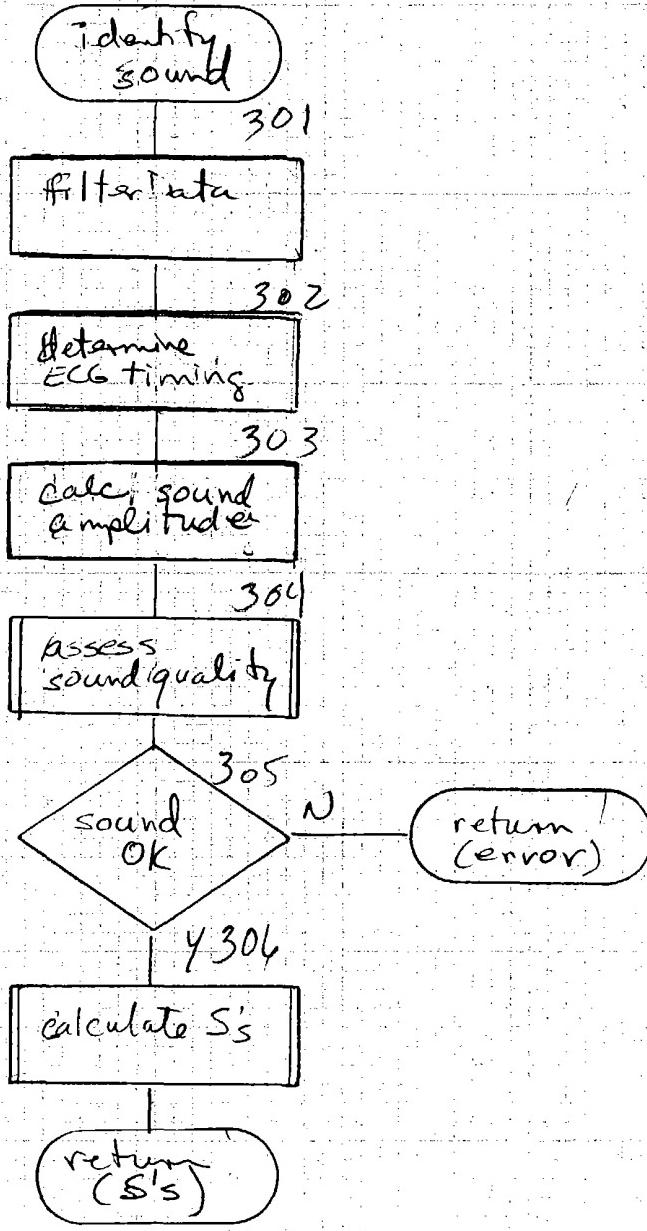

Fig 3A



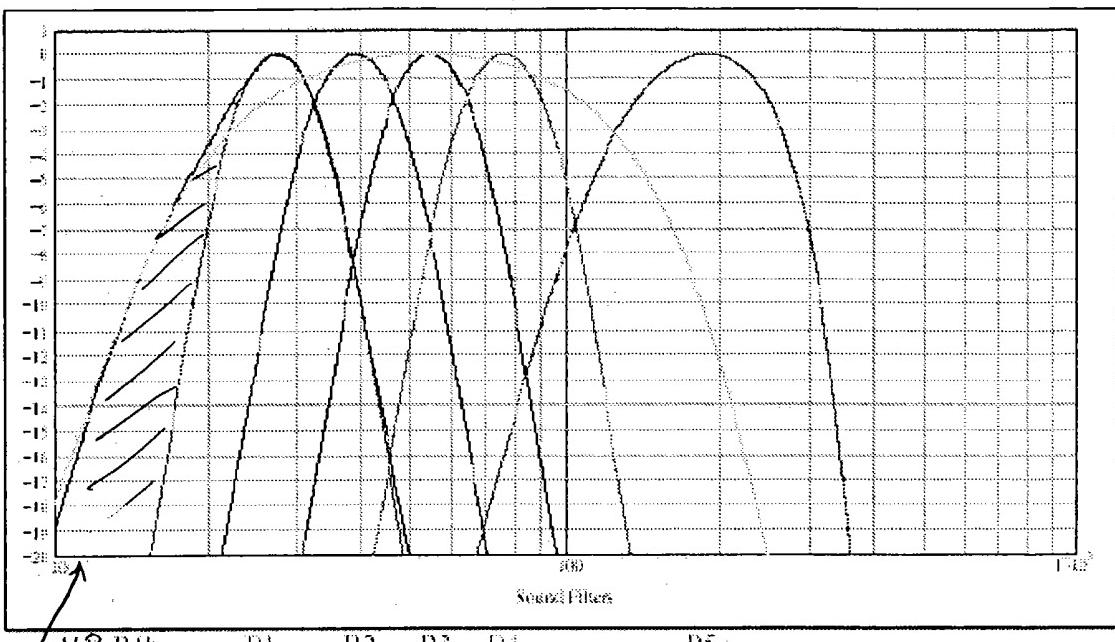

301

Fig 3B

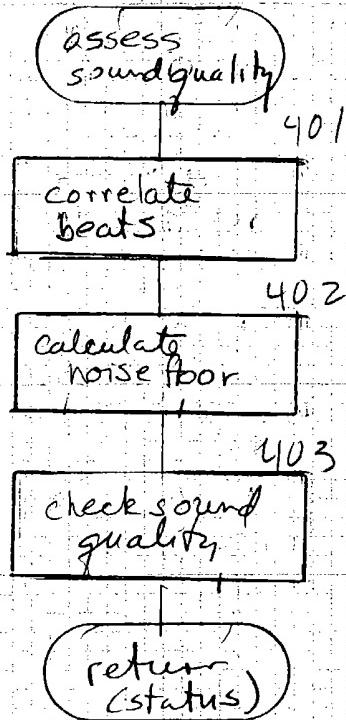

Fig 4



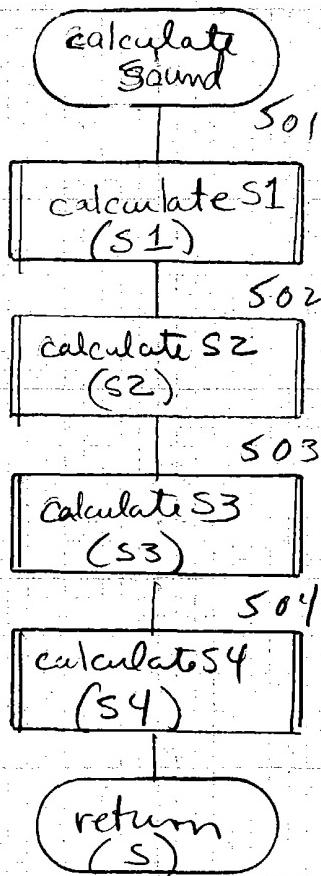

Figs

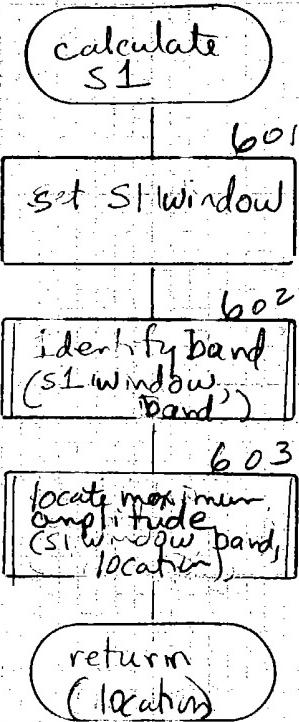

Fig 4

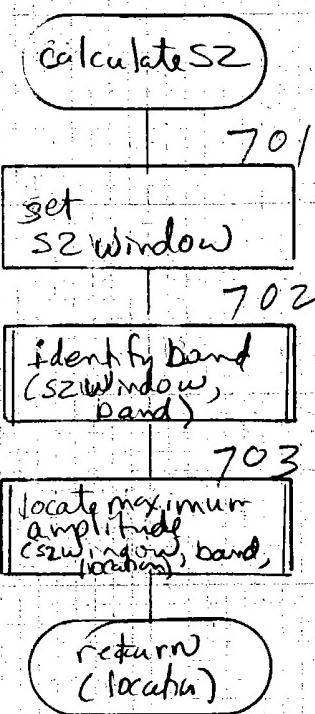

Fig 7

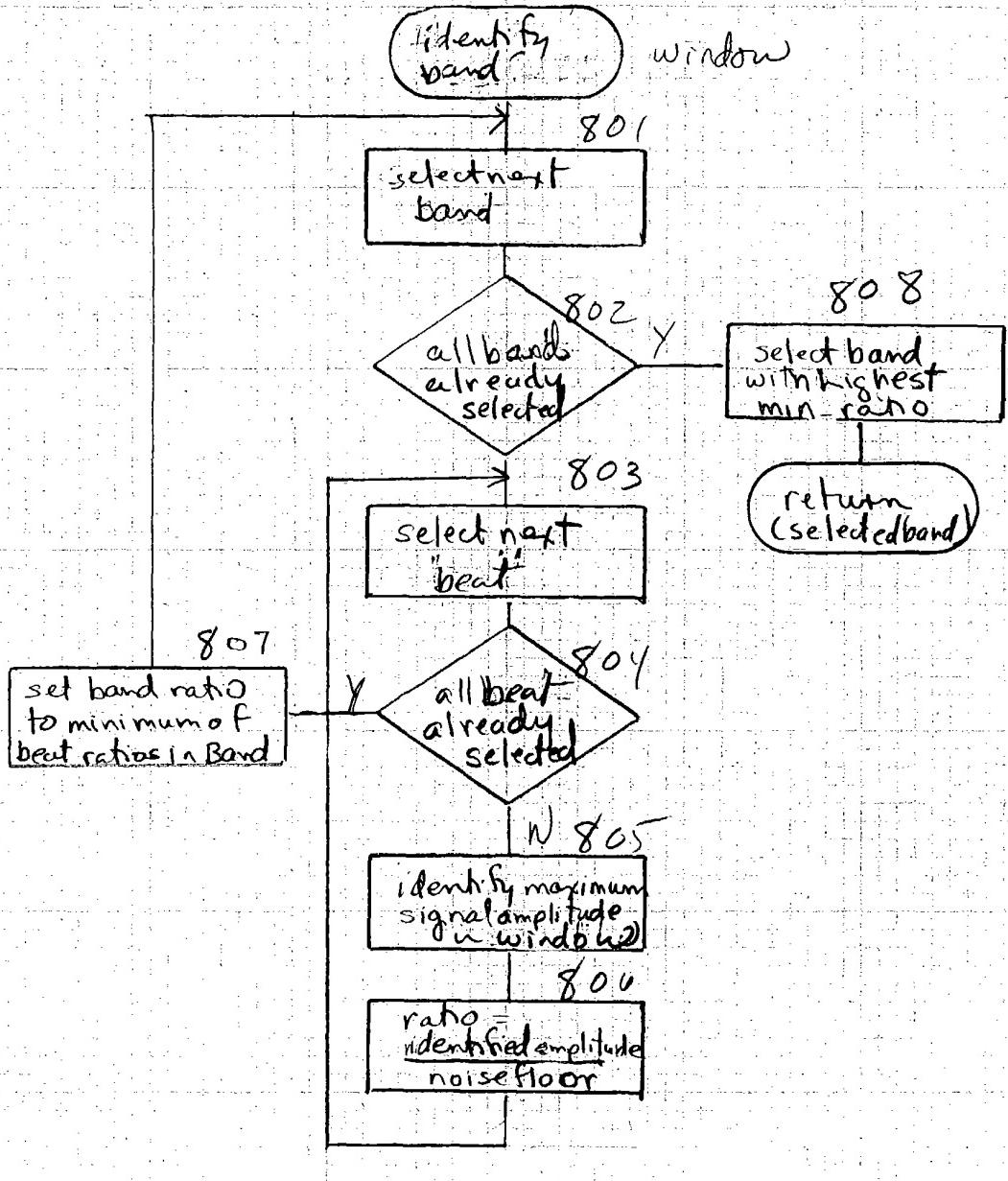

Fig. 8

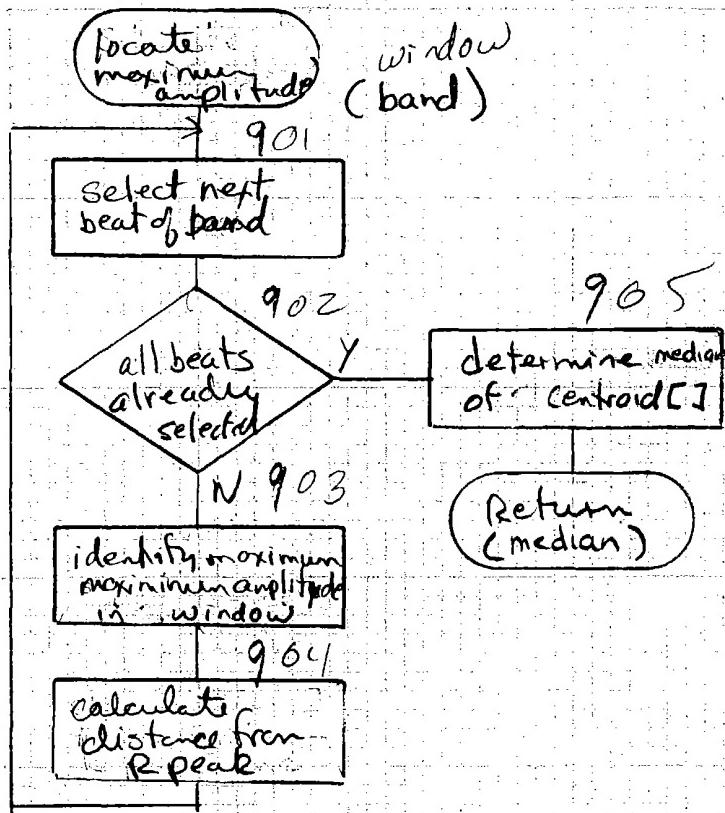

Fig. 9



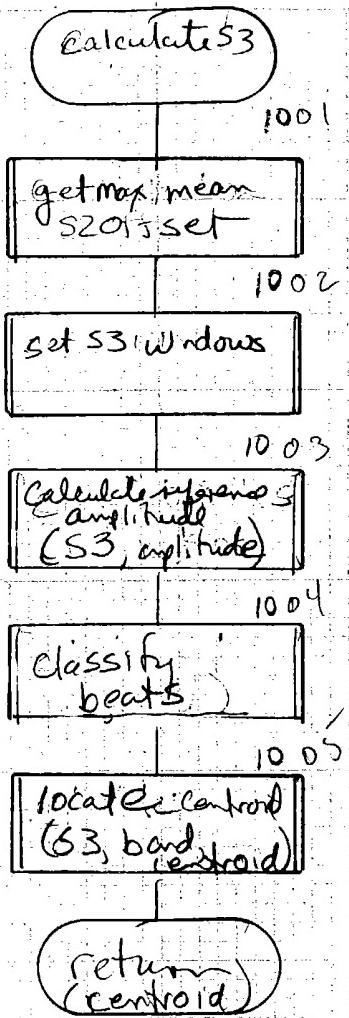

F. 810

Fig. 11

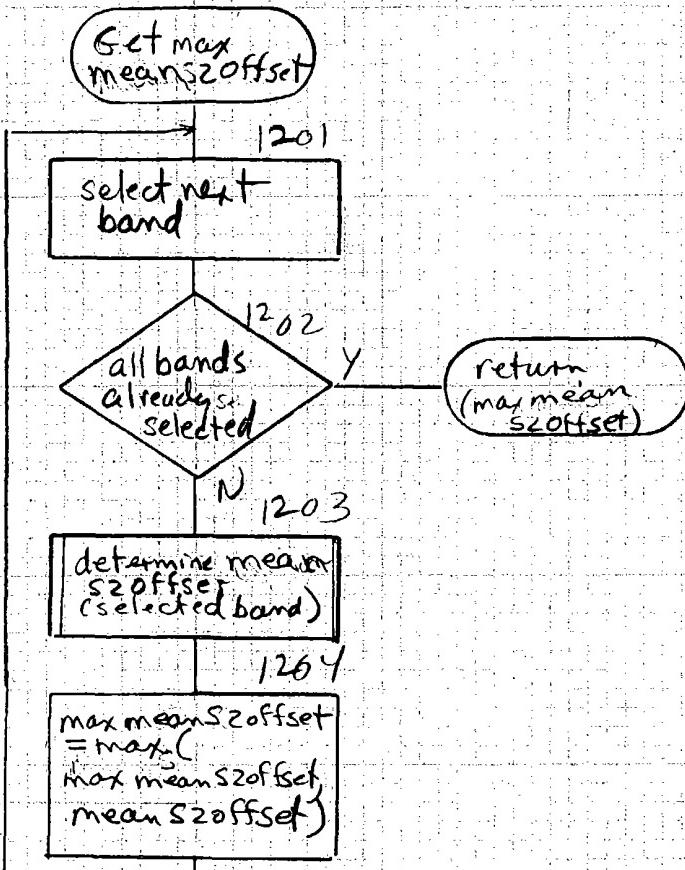

Fig 12

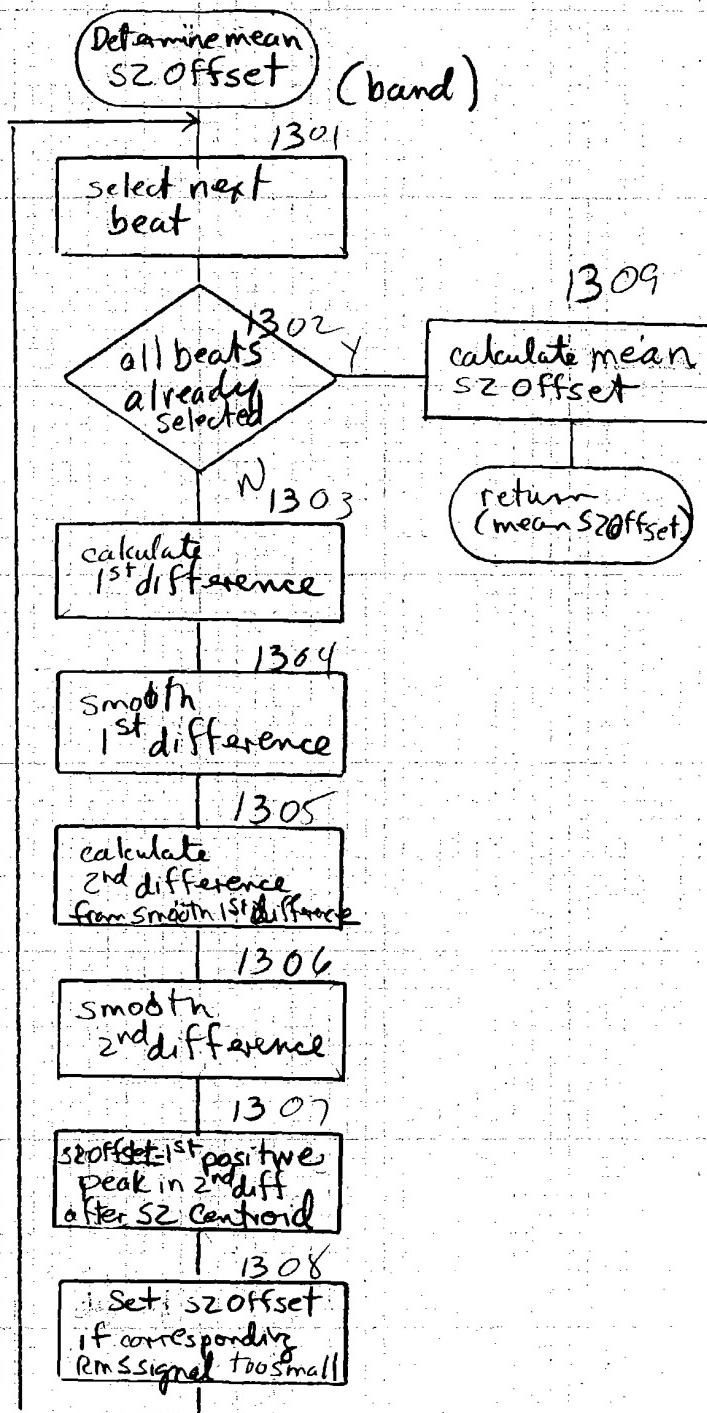

Fig 13

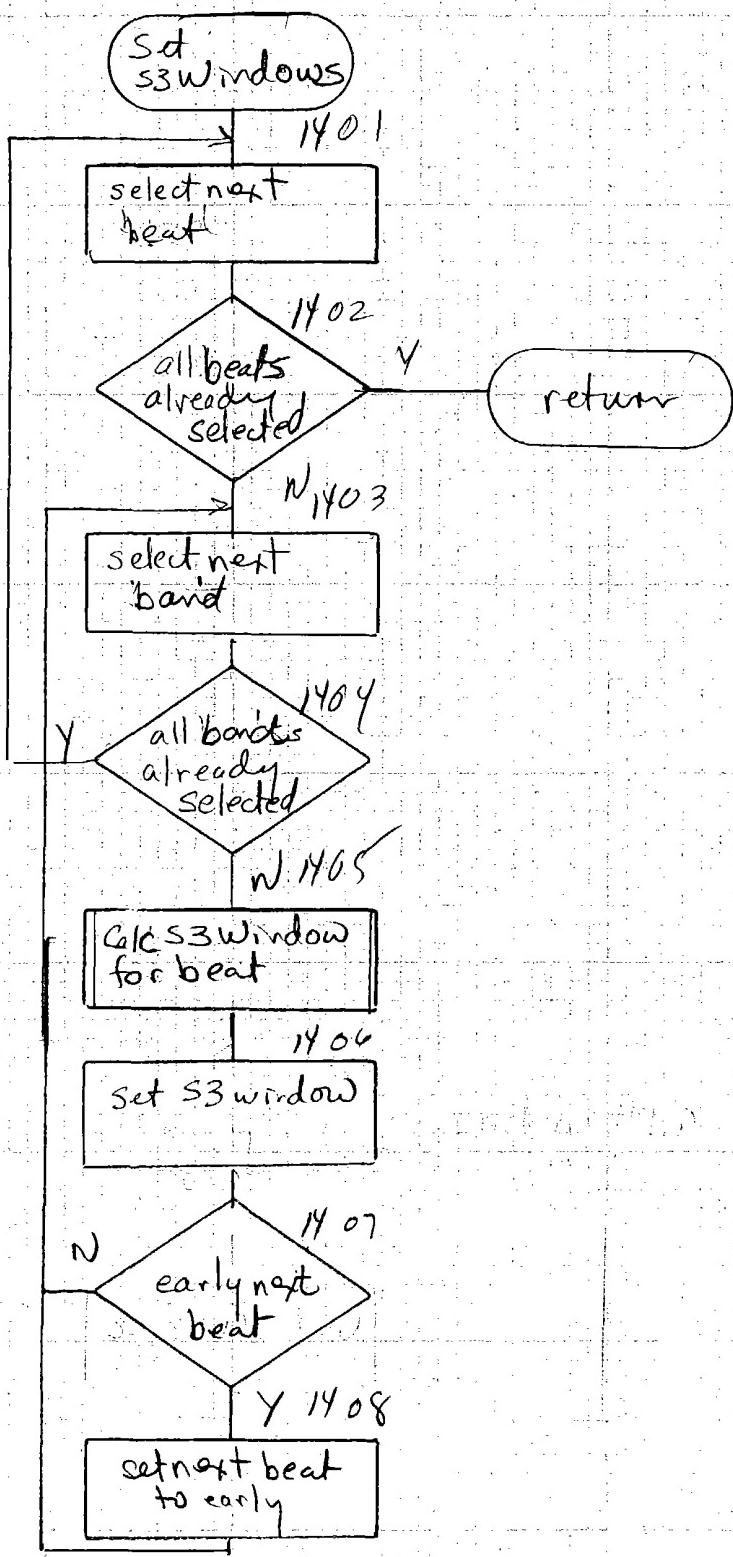

Fig 14

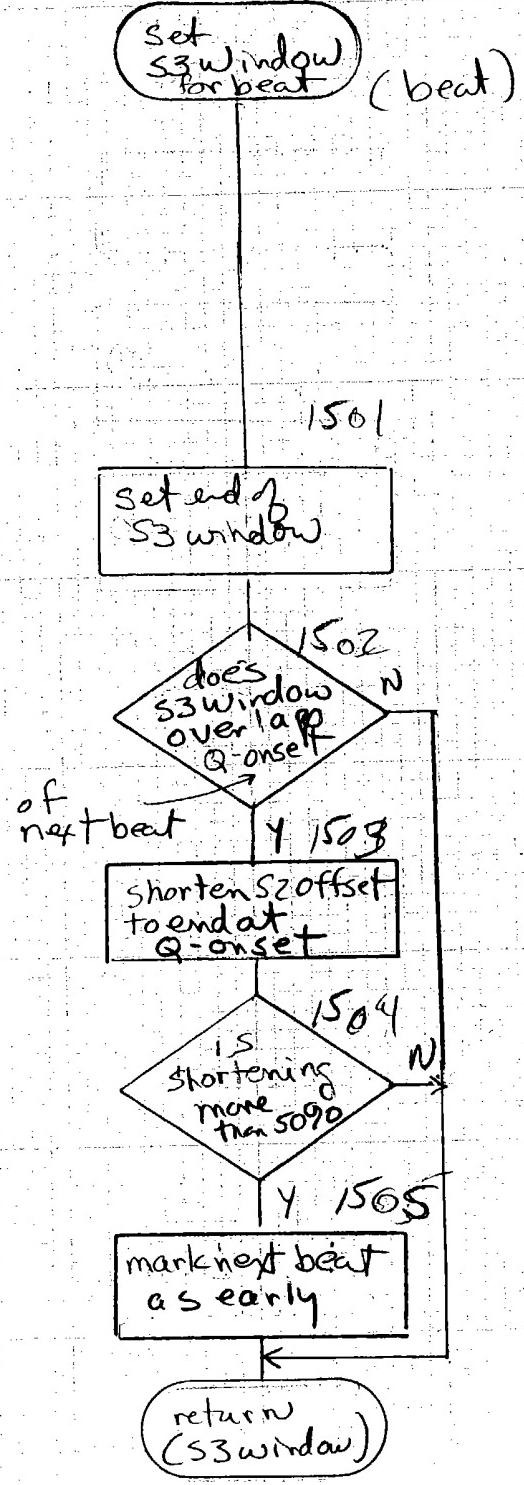

Fig 15

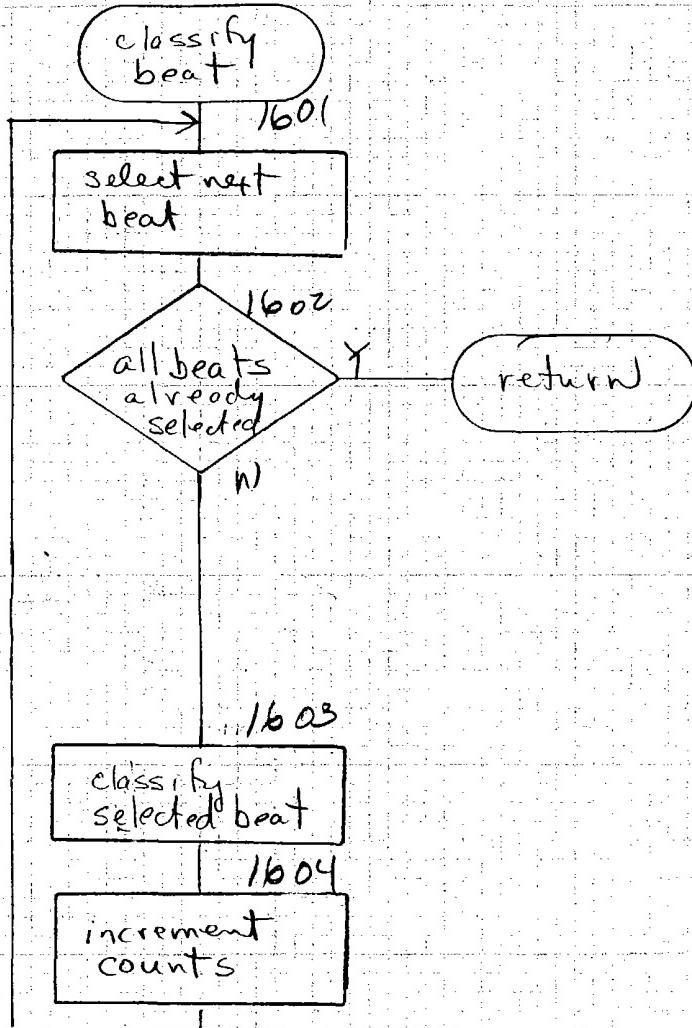

Fig 16

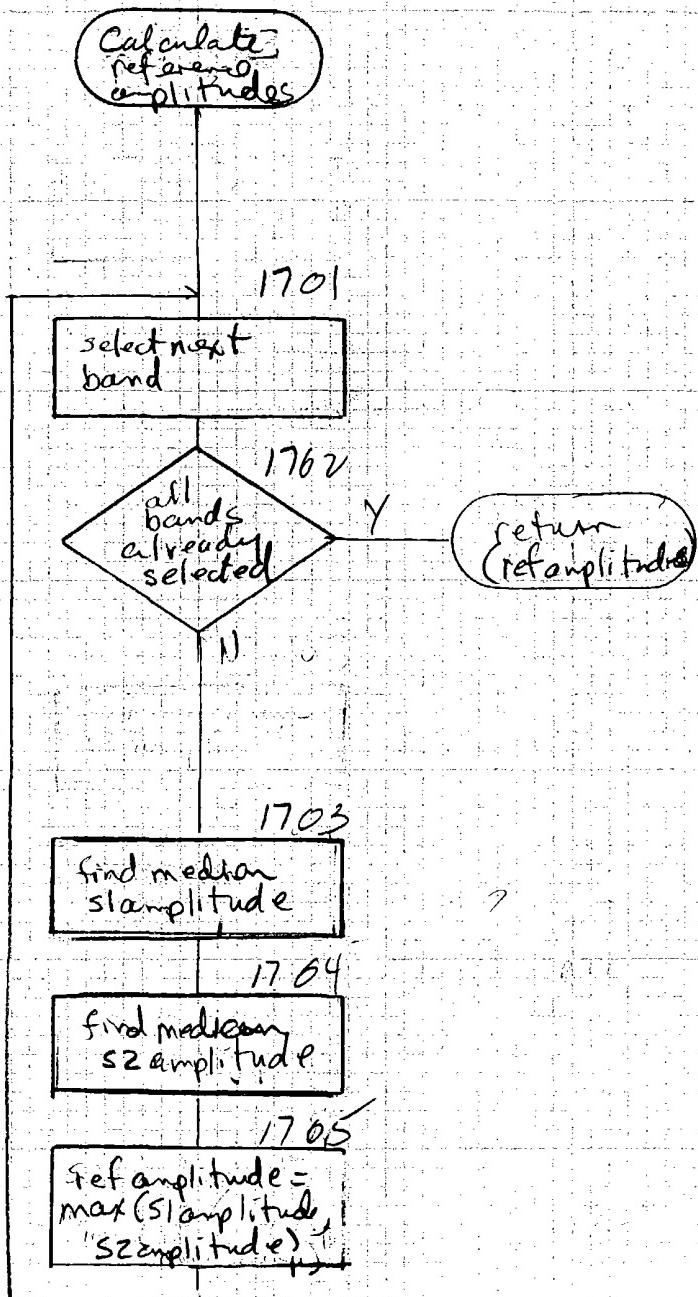

Fig 17

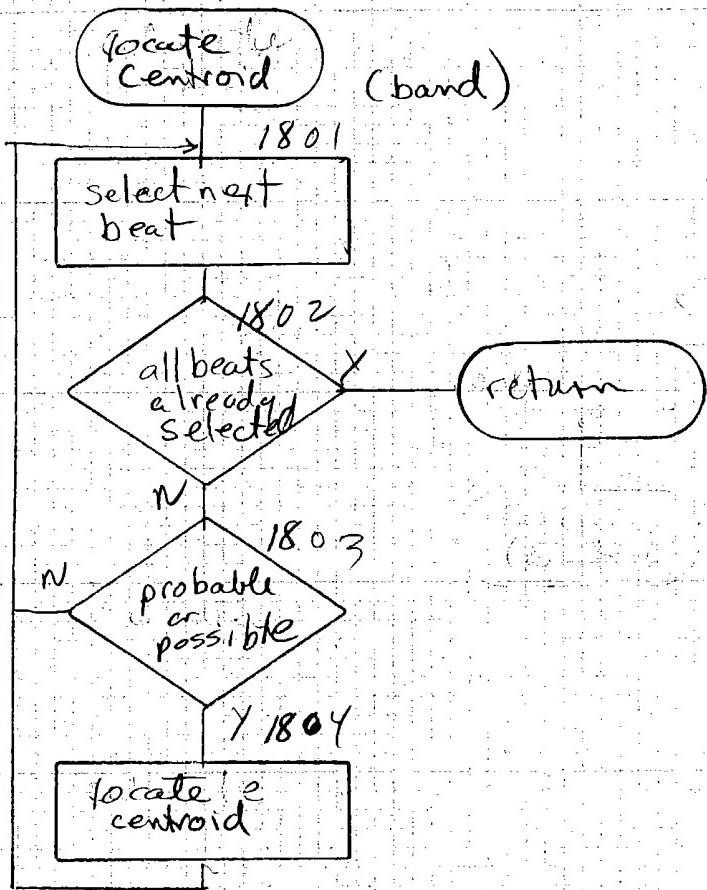

Fig 18

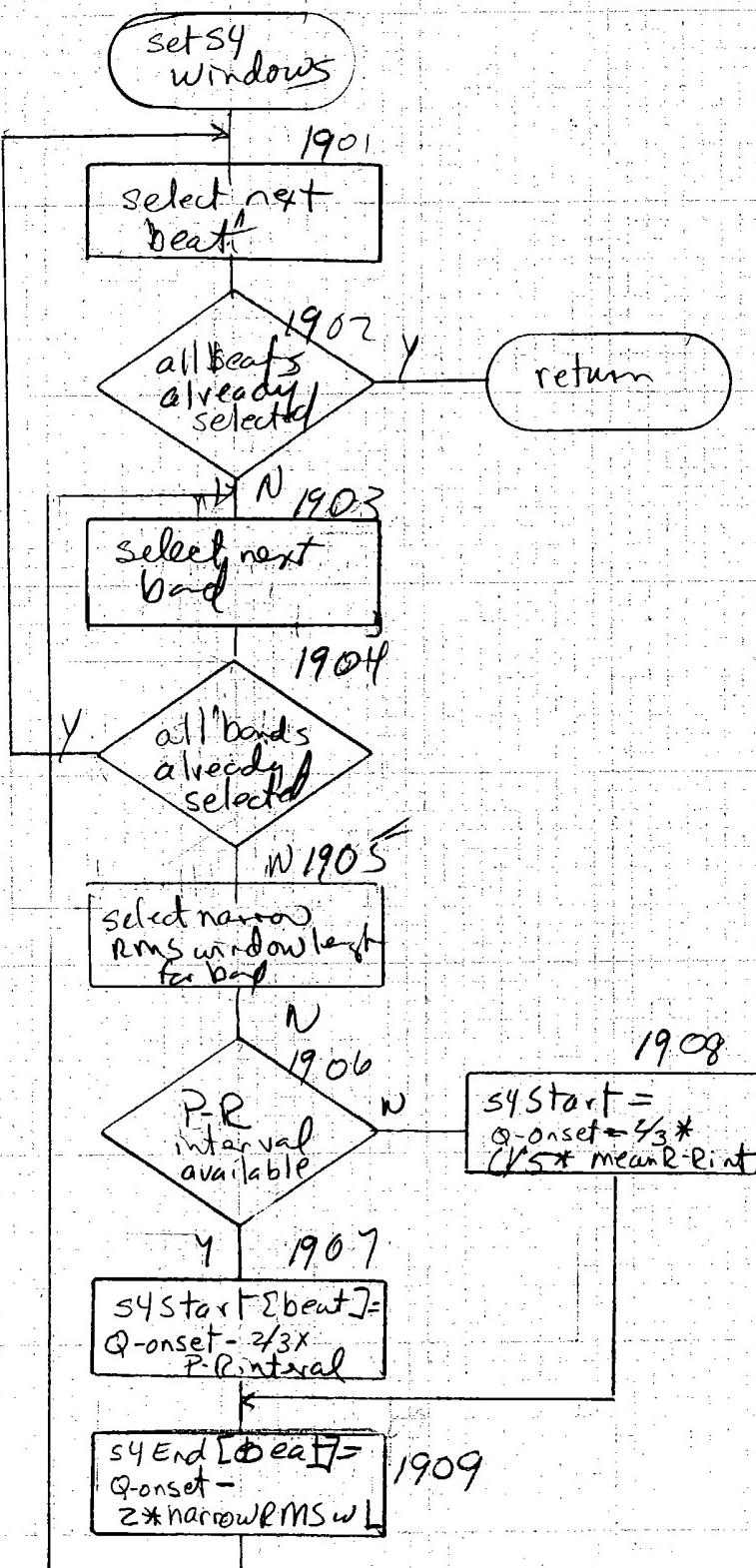

Fig 19